

# Anatomy Trace

Neck Anterior





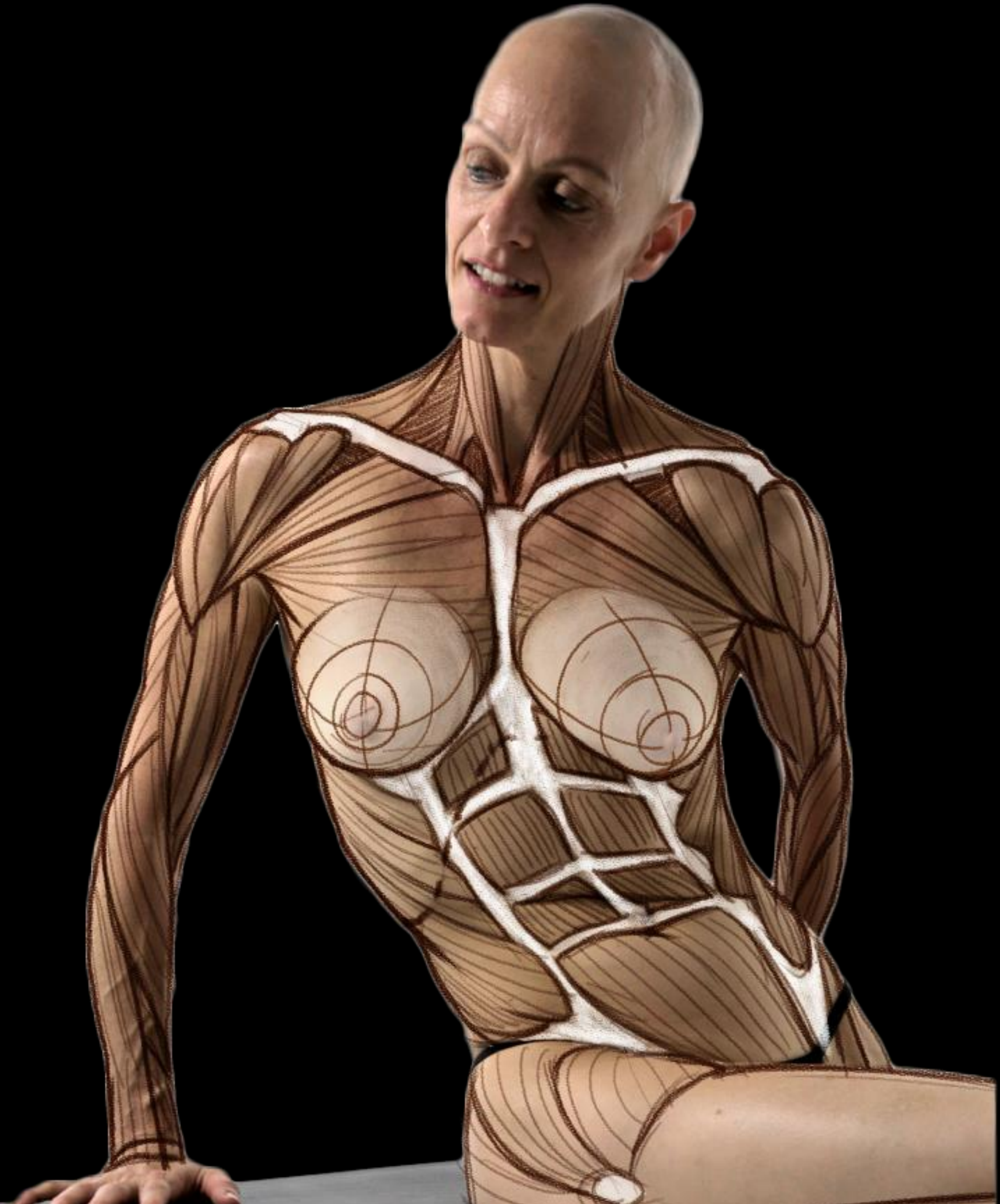

# Anatomy Trace

- Digitally Trace Anatomy of the Neck (Anterior)
- Photoshop, Procreate, Clip Studio, Etc.
- Four Labeled Tracings
  - Anterior (Male & Female)
  - Lateral (Male & Female)





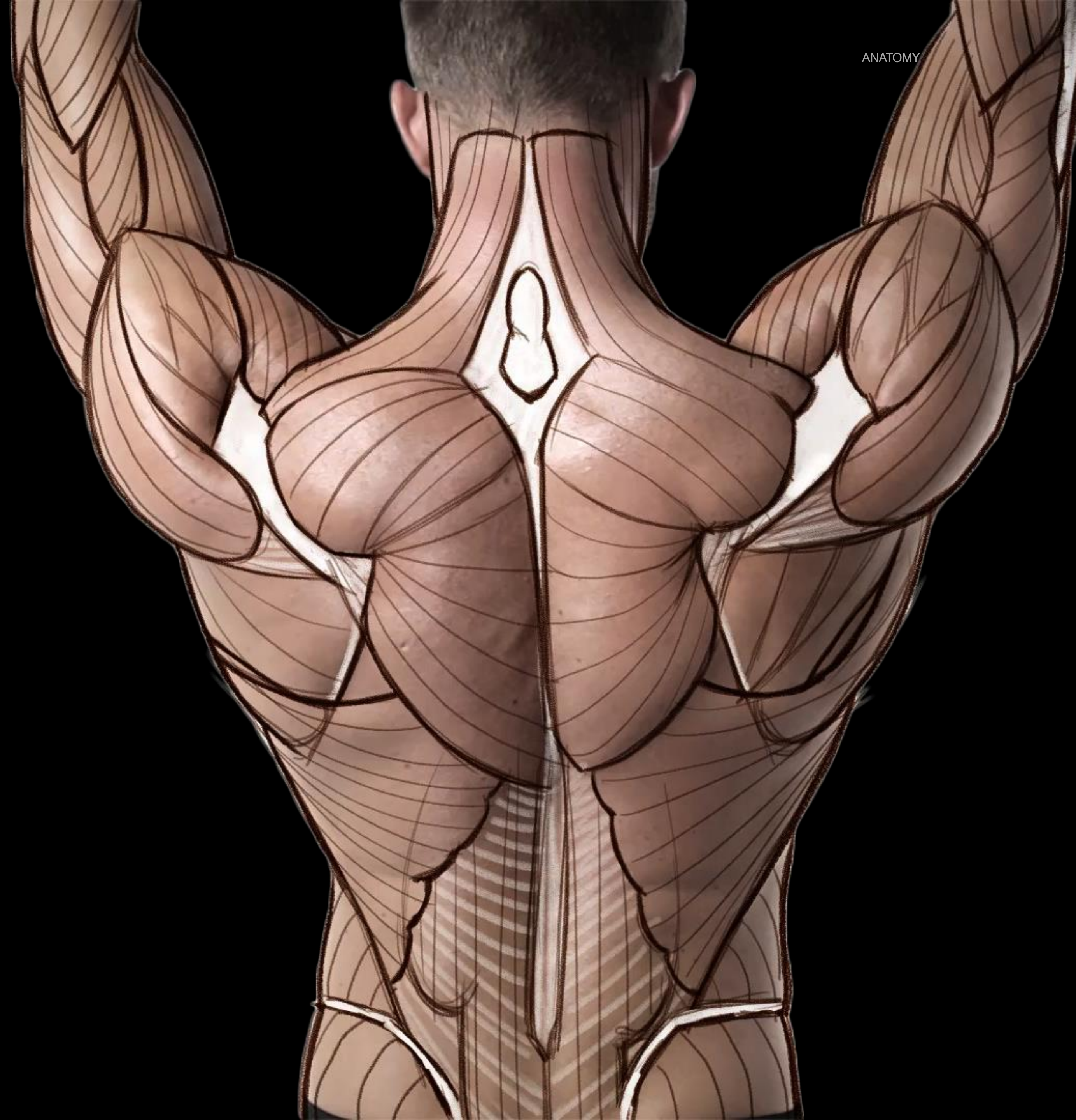

# Anatomy Trace

- Anatomy to Include
  - Trapezius
  - Sternocleidomastoid
  - Levator Scapulae (if visible)
  - Platysma
  - Digastricus
  - Mylohyoid
  - Sternohyoid
  - Omohyoid
  - Scalenus Medius

